blue For the protection of injured tissue CASE REPORT

Lesions at the mucous membrane of the cheek



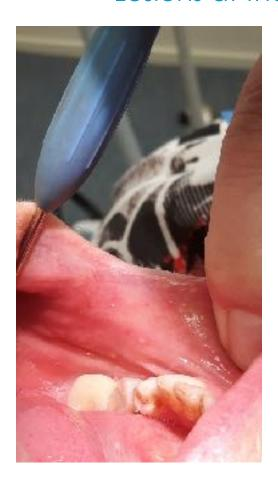

- General practitioner Doctor diagnosed it as Candida
- Dental hygienist wanted 2nd opinion because she did not share this opinion
- Dental surgeon diagnosed it as diminished immuun resistance
- Therapy: rinse 2 times daily with blue®m mouthwash

blue CASE REPORT oxygen for health For the protection of injured tissue

Lesions at the mucous membrane of the cheek



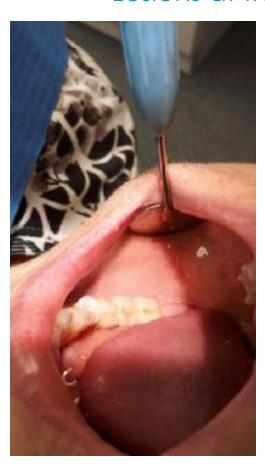

After using the blue®m mouthwash twice a day during two weeks

blue CASE REPORT oxygen for health For the protection of injured tissue

Lesions at the mucous membrane of the cheek



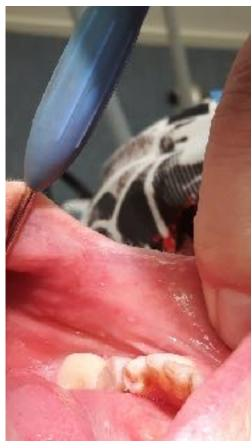

Before blue®m



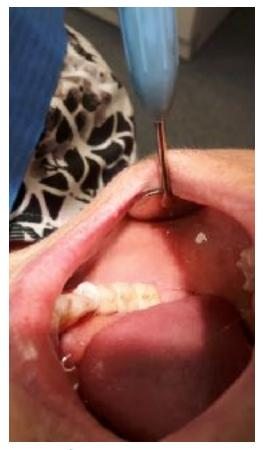

After blue®m