



Guided tissue regeneration Pat B.W

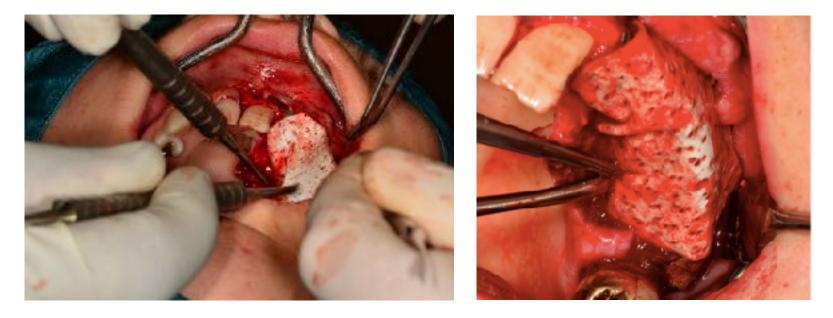





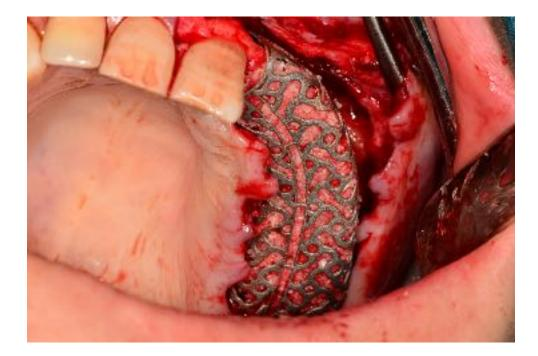

During surgery



DUG O

CASE REPORT

blue®m, for the protection of injured periodontal tissue

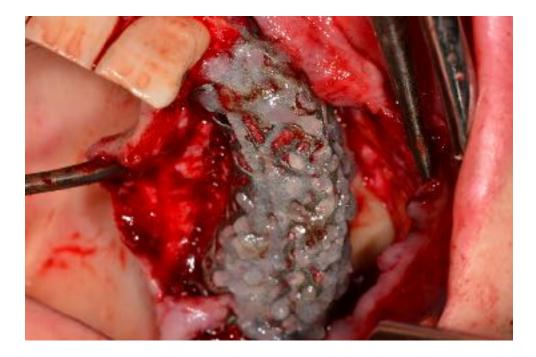

Applying blue®m oral gel during surgery





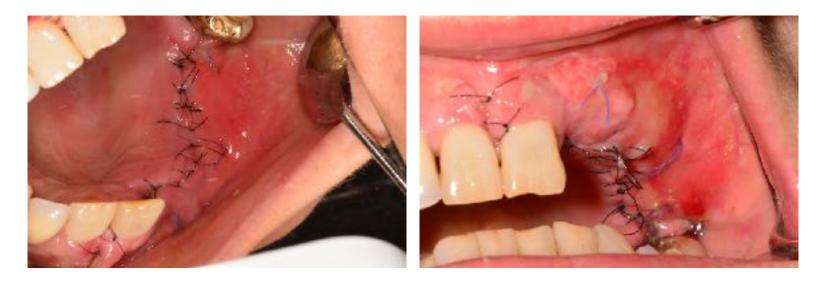

1 day postoperative





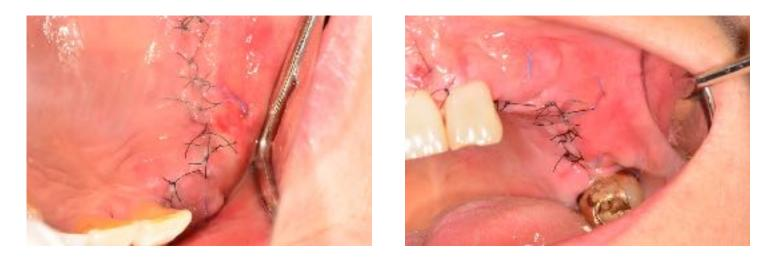

5 days postoperative





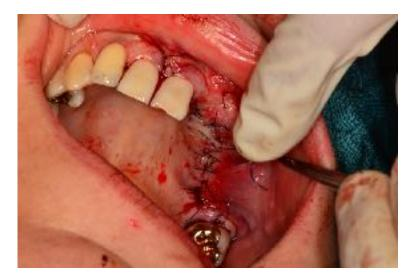

Wound directly after surgery

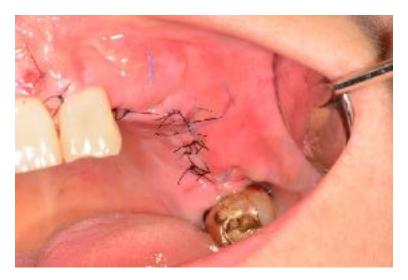

Wound after 5 days blue®m oral gel